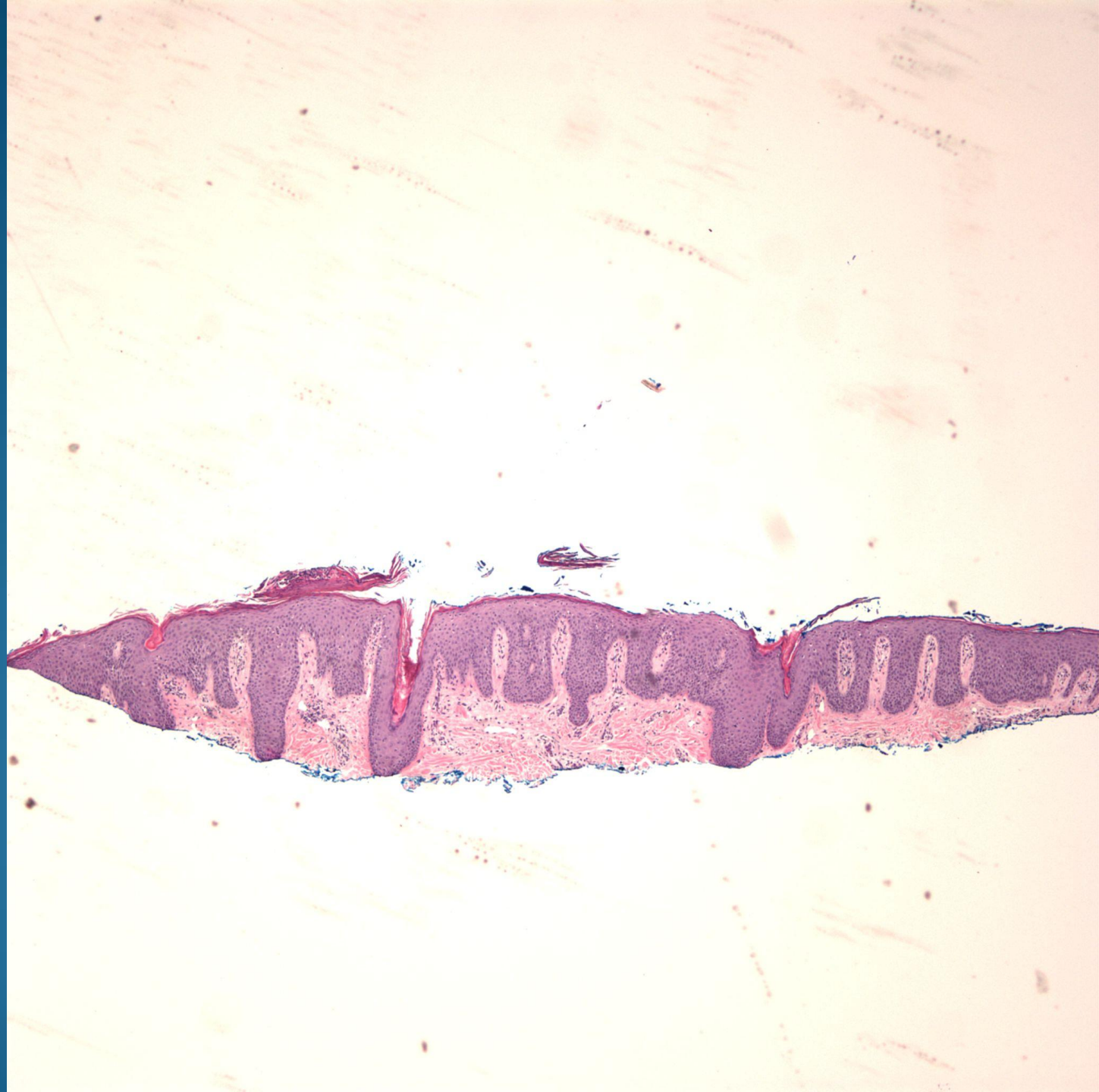
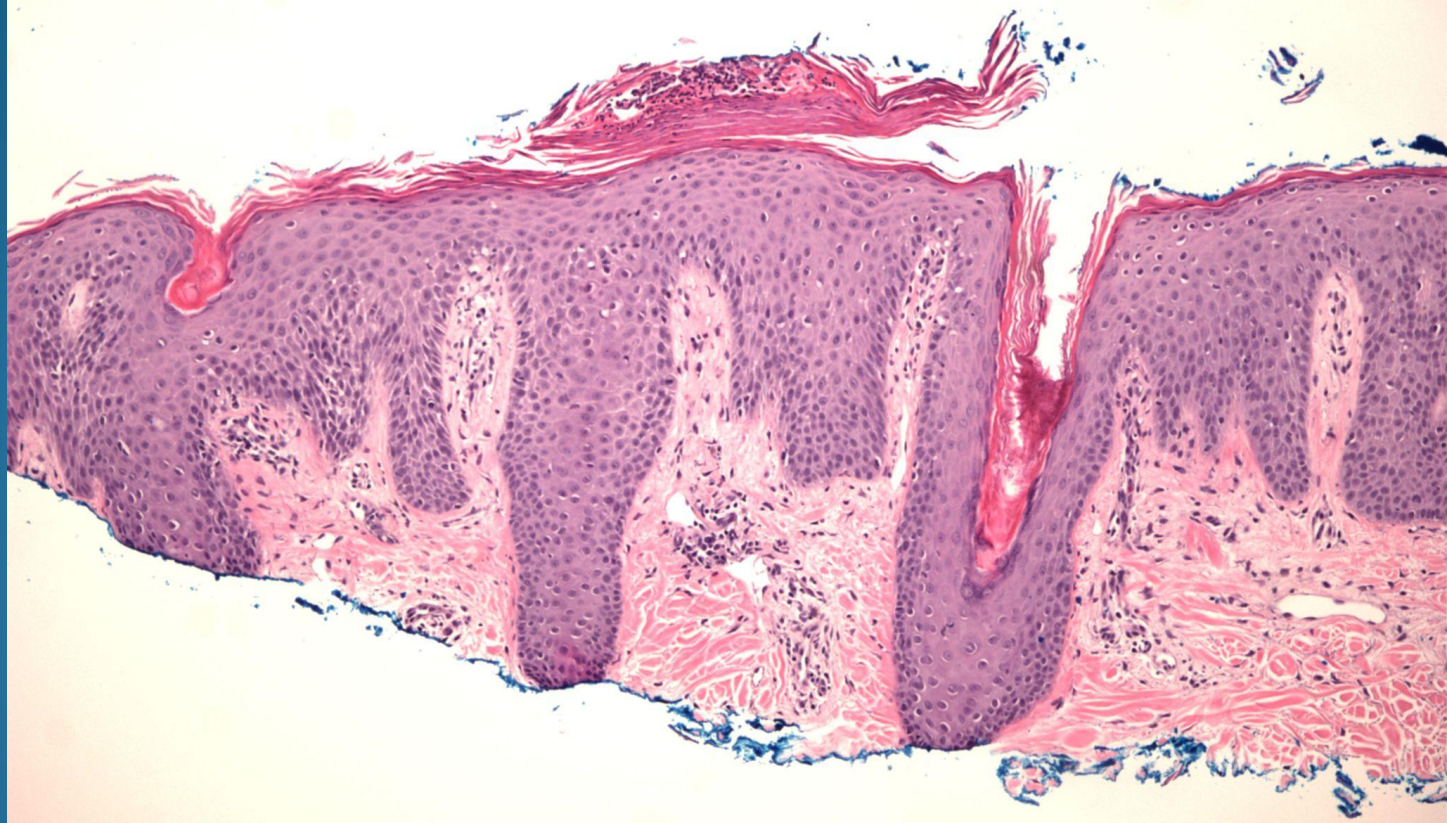
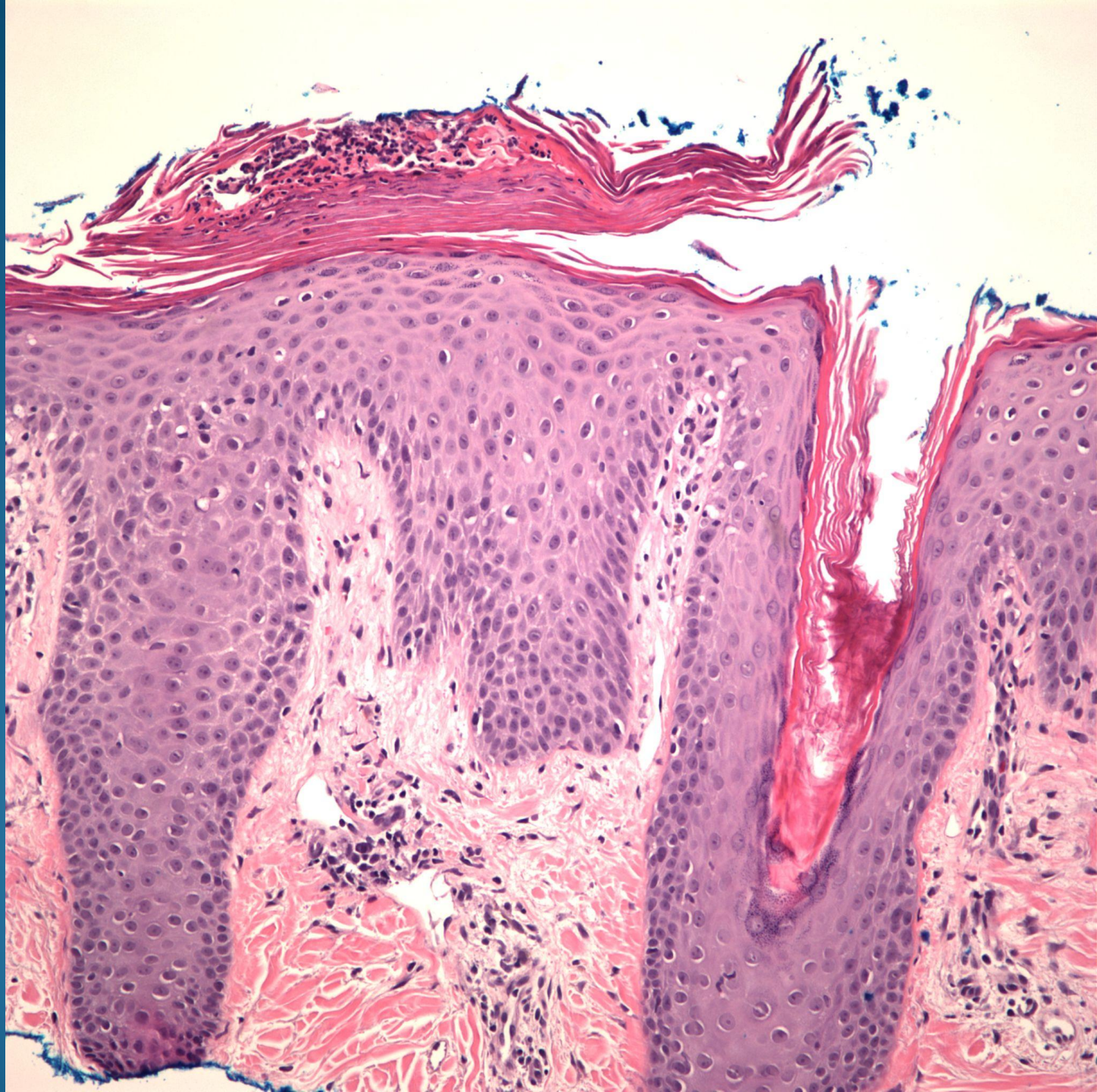
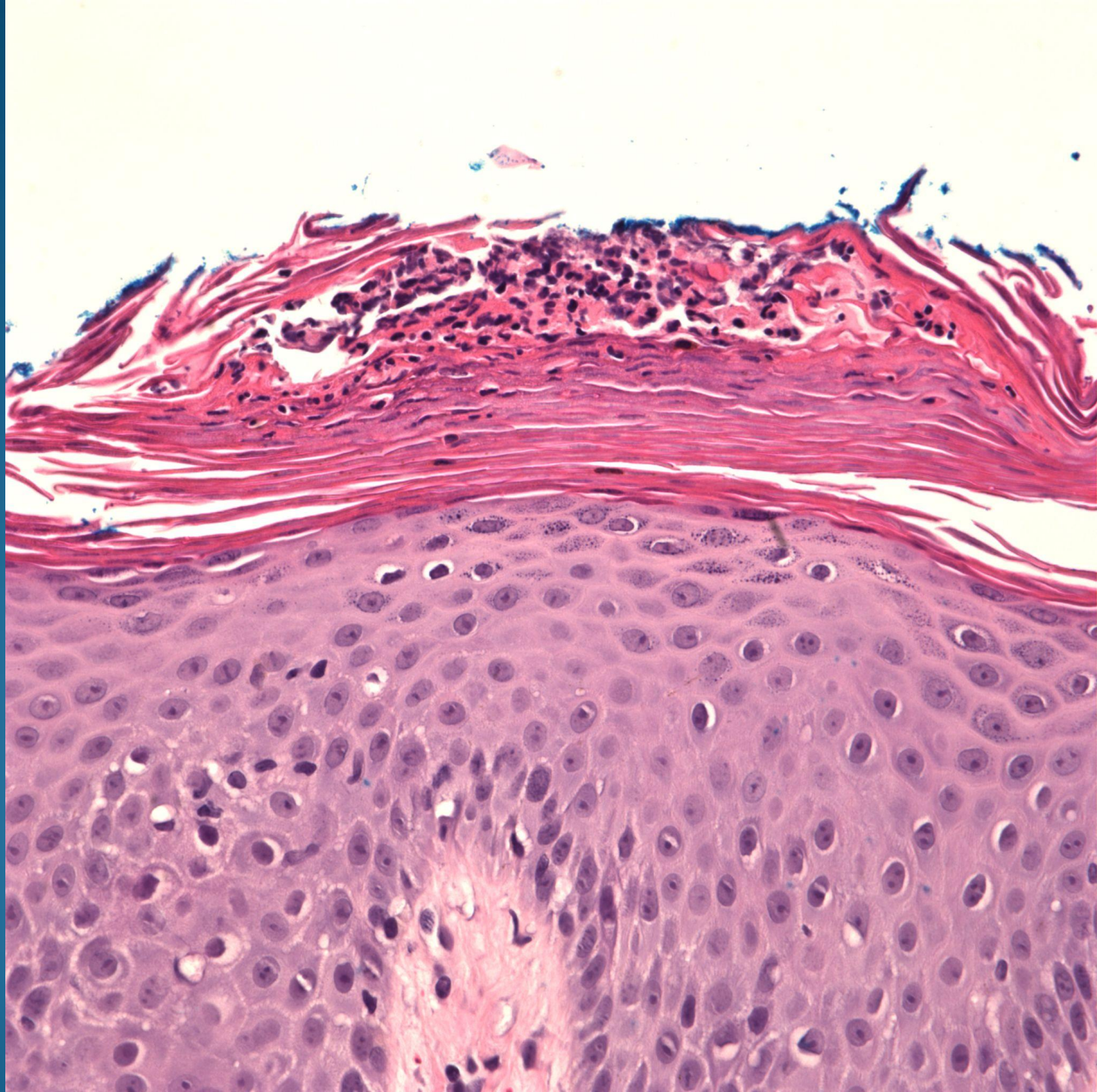




# Seborrheic Dermatitis

# Pearls



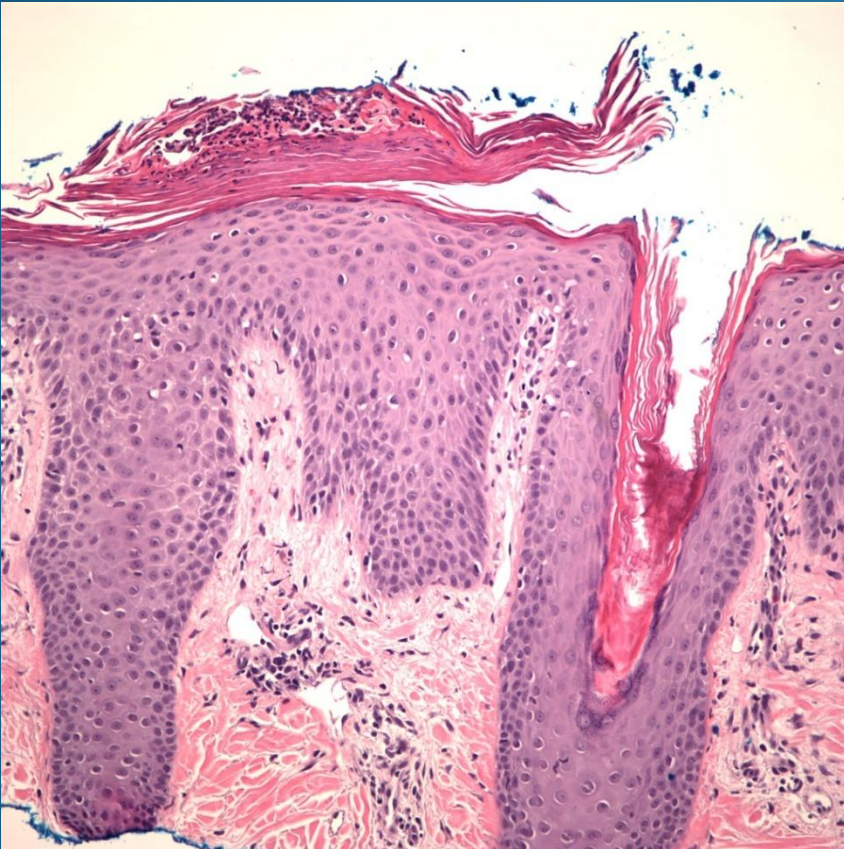

- Intracorneal collection of neutrophils at infundibular lip
- Rule out Psoriasis
- Rule out Dermatophyte